

If you are viewing this course as a recorded course after the live webinar, you can use the scroll bar at the bottom of the player window to pause and navigate the course.

This handout is for reference only. It may not include content identical to the powerpoint. Any links included in the handout are current at the time of the live webinar, but are subject to change and may not be current at a later date.



Otoscopy

Robert A. Battista, M.D.

Ear Institute of Chicago, LLC
Hinsdale, IL

Assistant Professor
Northwestern University



Acknowledgements

- Gulya, A.J., et al. Surgery of the Ear, 6th Ed., People's Medical Publishing House, 2010
- Hawke, M. Ear Disease: An Essential Slide Collection. Grower Medical Publishing
- Netter, J. Anatomy Images

Ear Institute of Chicago, LLC

External Auditory Canal



External Auditory Canal: Anatomy



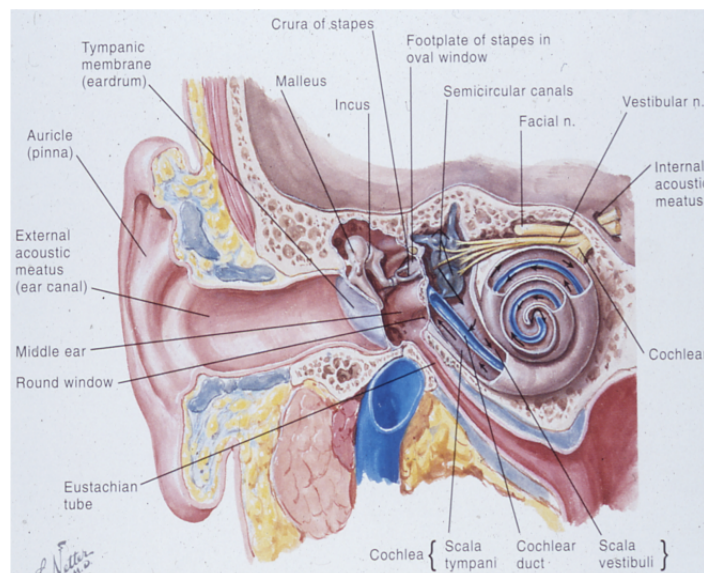

External Auditory Canal: Anatomy



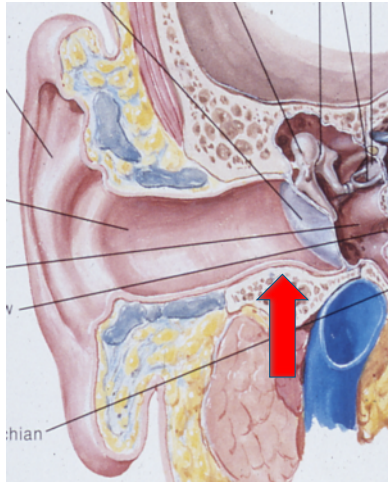

External Auditory Canal: Anatomy



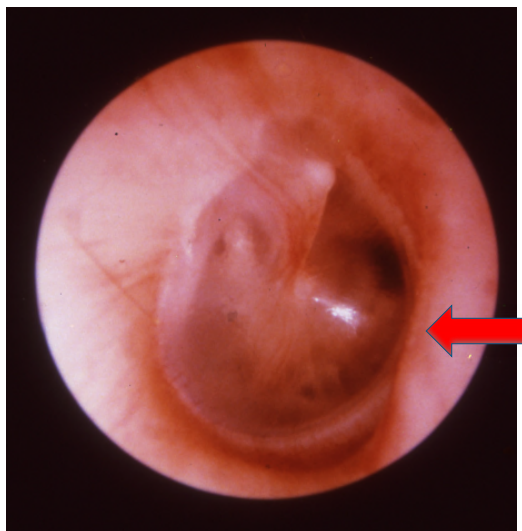

External Auditory Canal: Cerumen



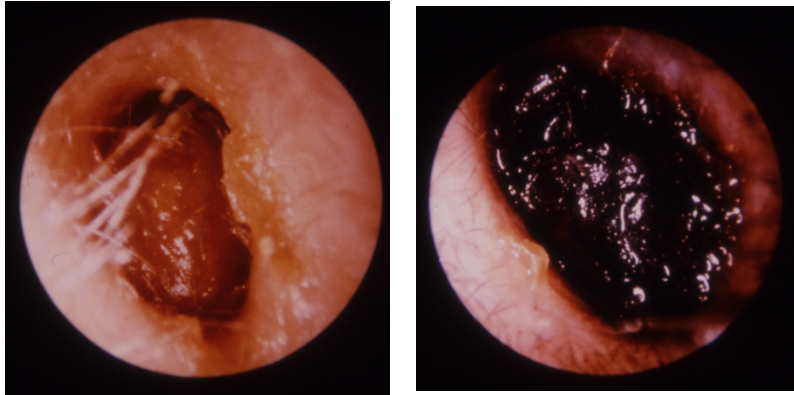

External Auditory Canal: Exostoses



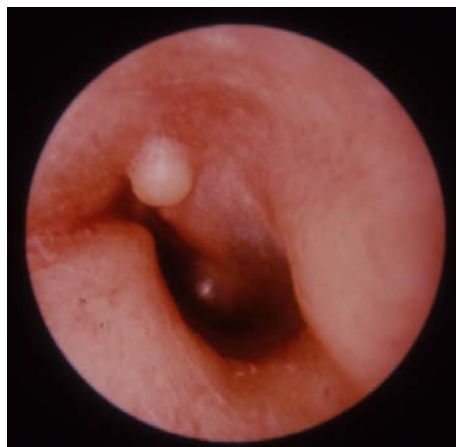

External Auditory Canal: Epidermoid Inclusion Cyst



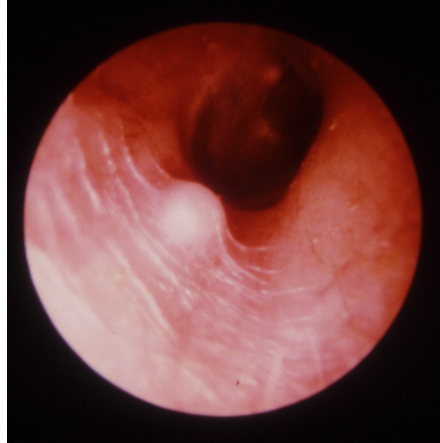

External Auditory Canal: Osteoma



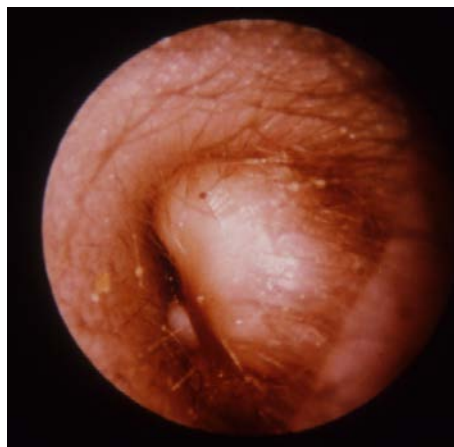

CT Scan of Osteoma



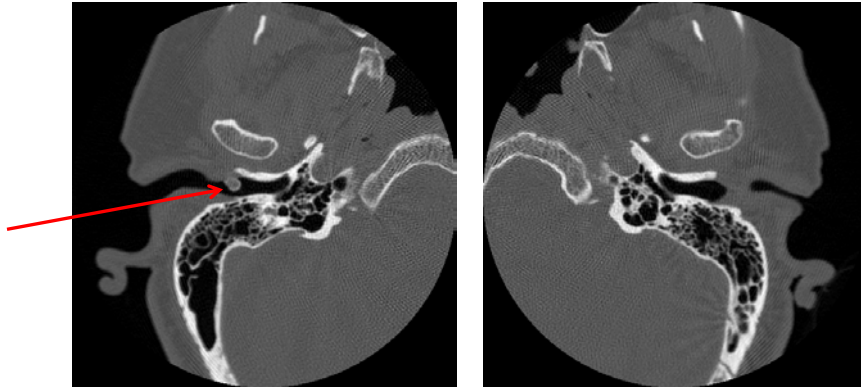

External Auditory Canal: Papilloma



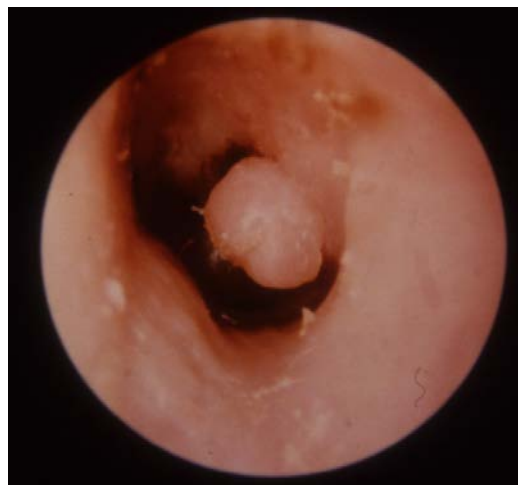

External Auditory Canal: Otomycosis



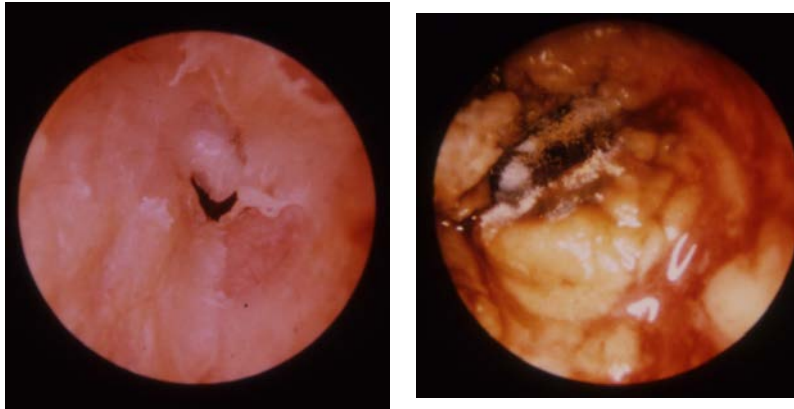

External Auditory Canal: Otomycosis



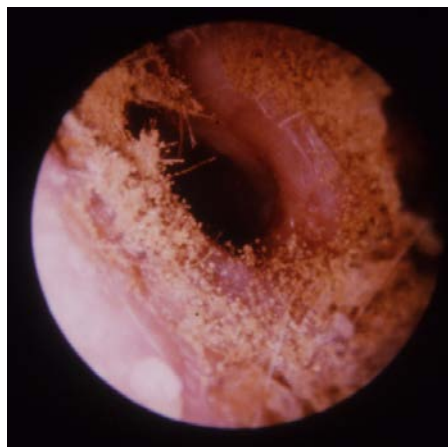

External Auditory Canal: Furuncle



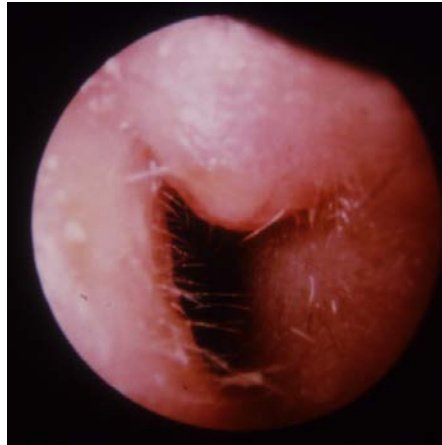

External Auditory Canal: Cholesteatoma



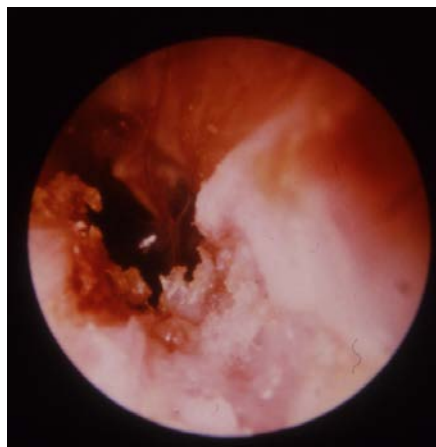

External Auditory Canal: Squamous Cell Carcinoma



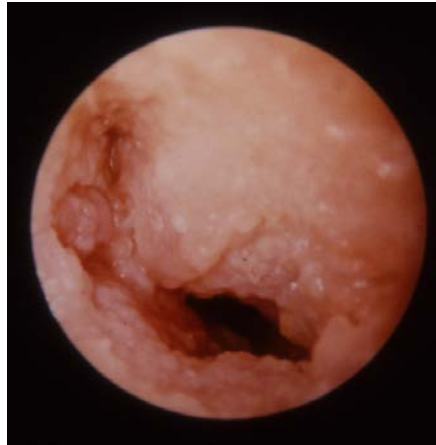

Tympanic Membrane



Tympanic Membrane: Anatomy



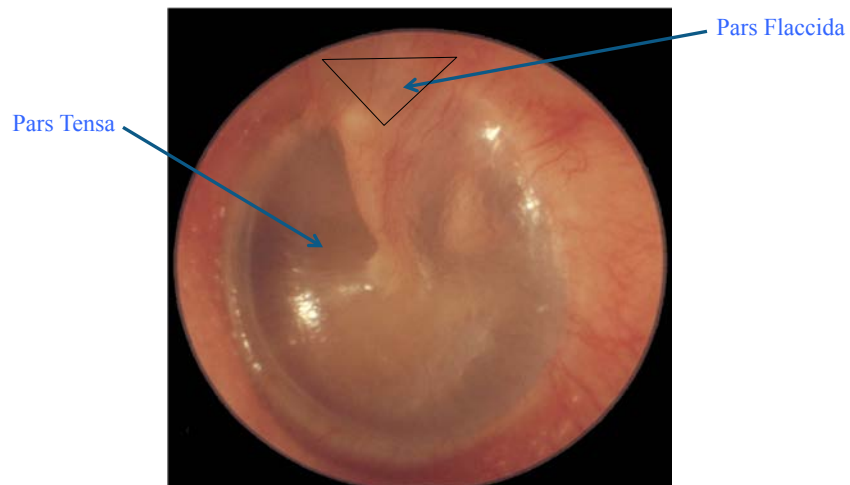

Tympanic Membrane: Anatomy



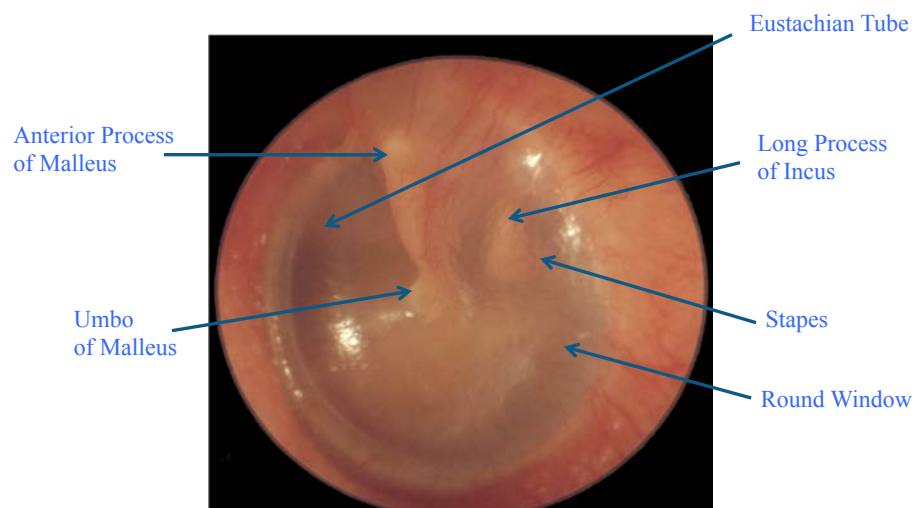

TM & Middle Ear: Anatomy



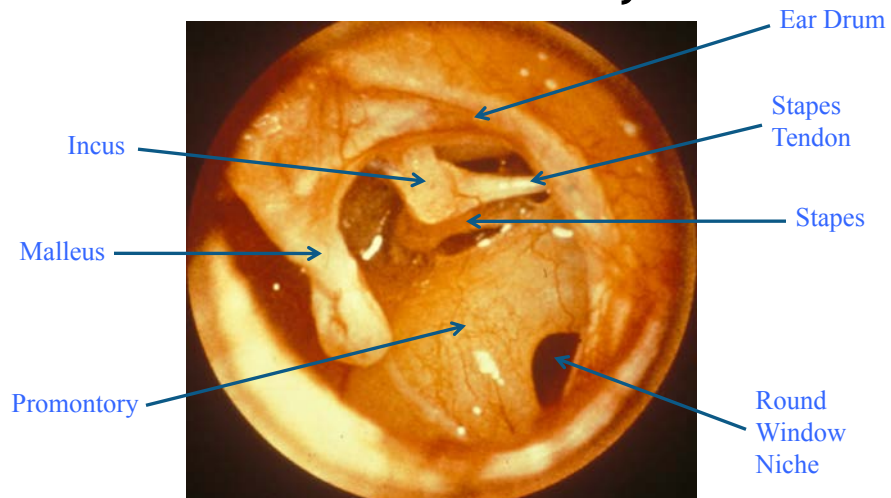

Ossicles



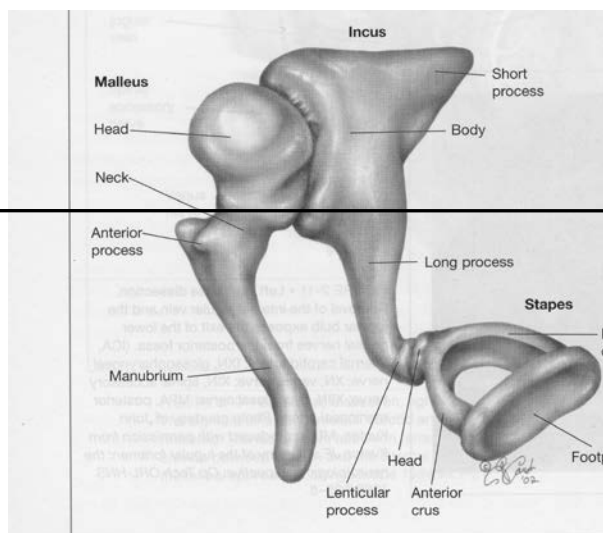

Tympanic Membrane: Tympanosclerosis



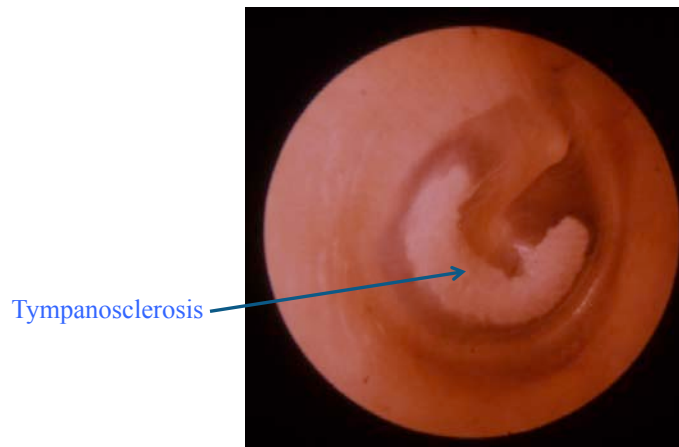

Tympanic Membrane: Tympanosclerosis, Extensive



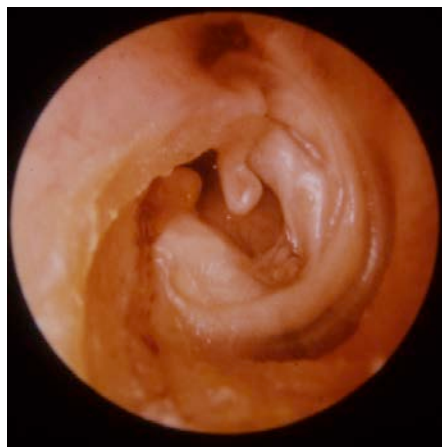

Tympanic Membrane: Monomeric Area



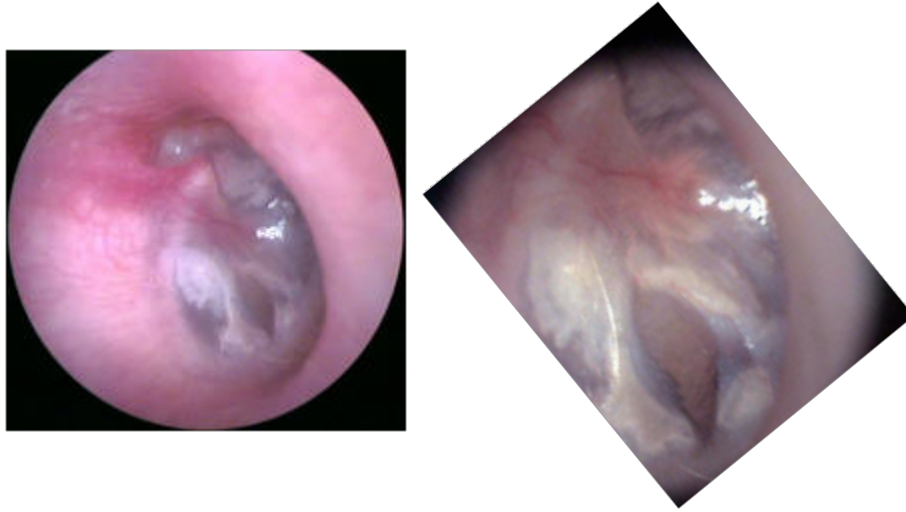

Tympanic Membrane: Chronic Myringitis



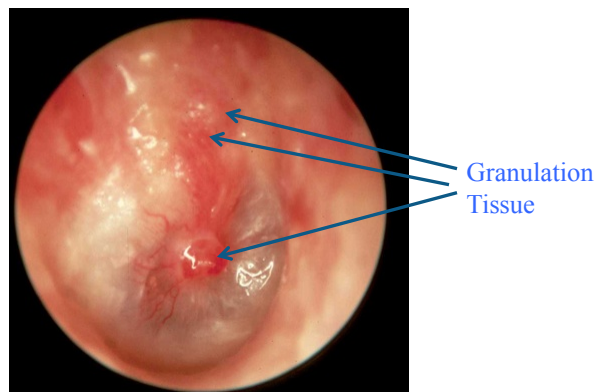

Tympanic Membrane: Chronic Myringitis



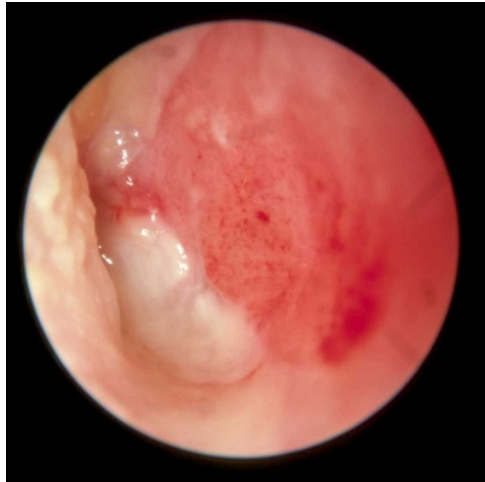

Tympanic Membrane: Perforation



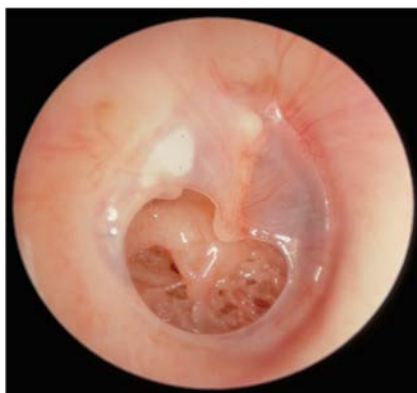

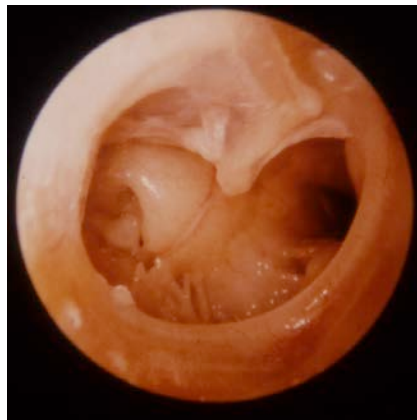

Tympanic Membrane:
Perforation, Healed

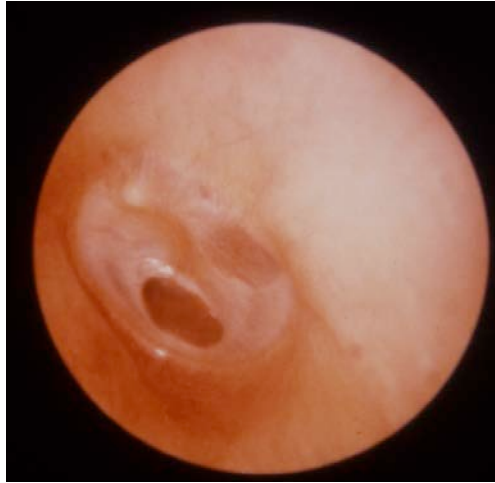

Tympanic Membrane: Out Pocket



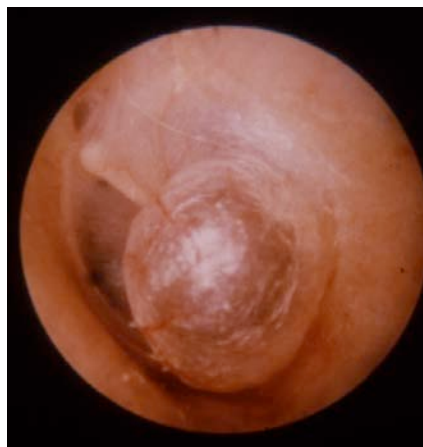

Cholesteatoma: Pars Flaccida

Cholesteatoma



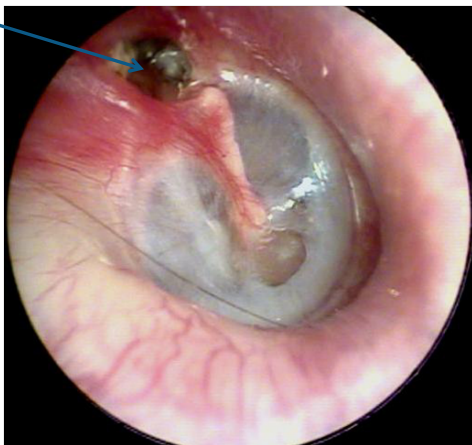

Cholesteatoma: Pars Flaccida

Cholesteatoma

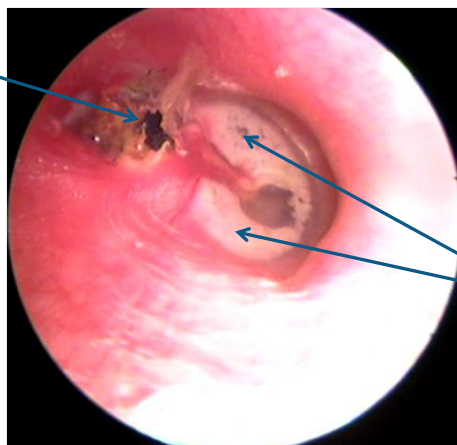

Tympanosclerosis

Cholesteatoma: Middle Ear



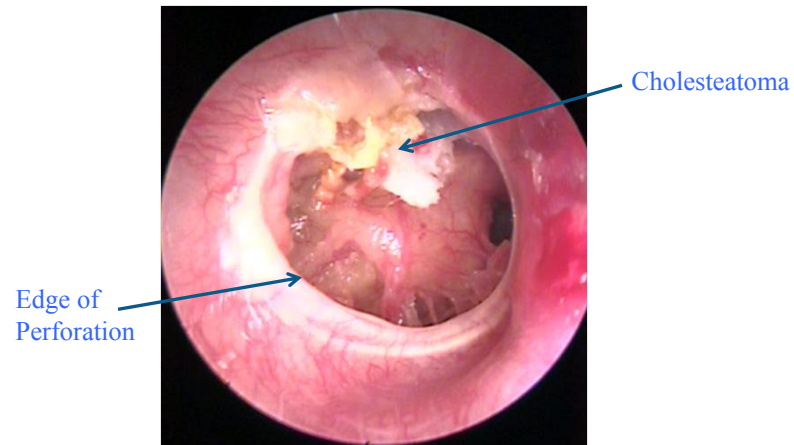

Tympanic Membrane: Adhesive Otitis Media



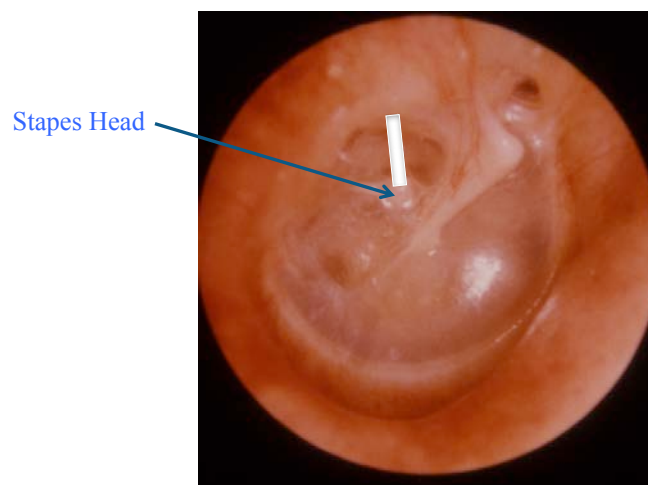

Tympanic Membrane: Adhesive Otitis Media



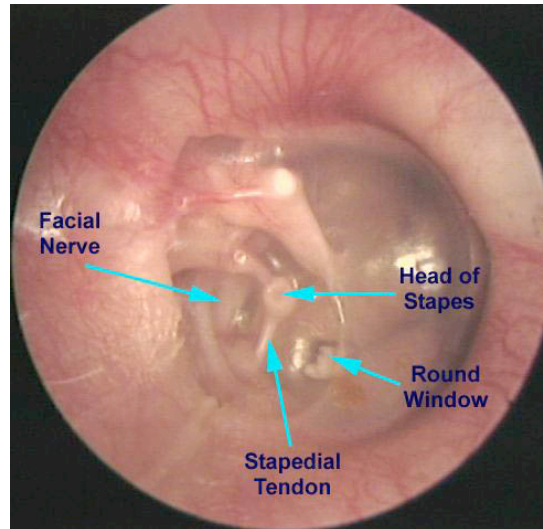

Facial Nerve Anatomy



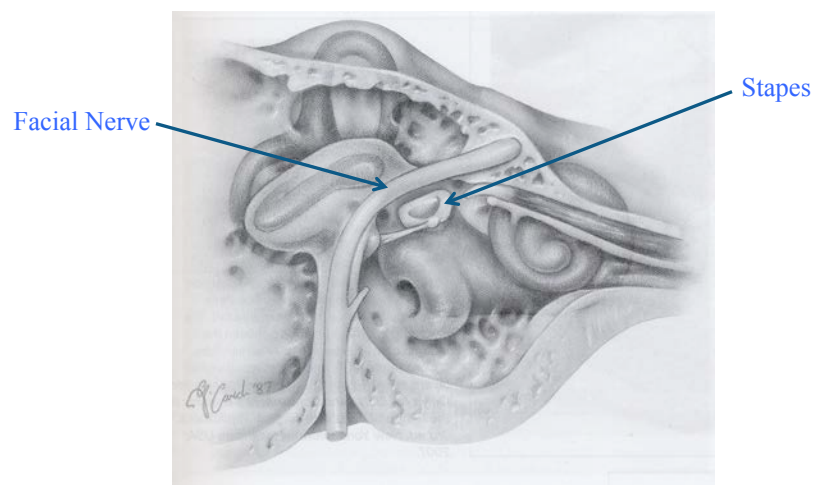

Tympanic Membrane:
Adhesive Otitis Media

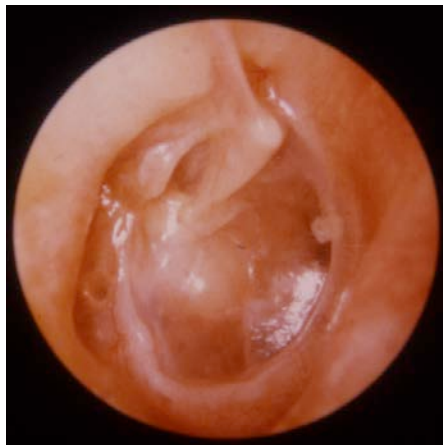

Tympanic Membrane:
Adhesive Otitis Media



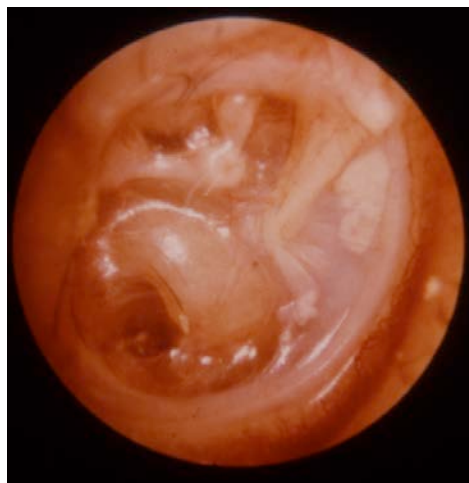

Pars Flaccida Retraction

Retraction



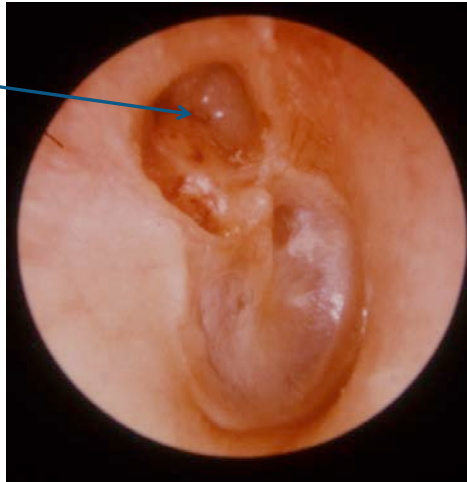

Middle Ear

continuedTM

Middle Ear: Serous Otitis Media



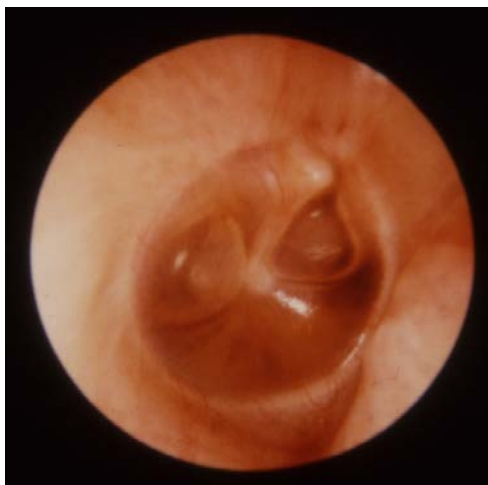

Middle Ear: Serous Otitis Media



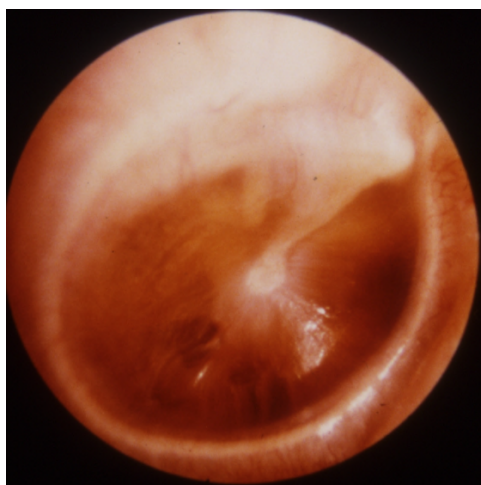

Middle Ear: Serous Cast

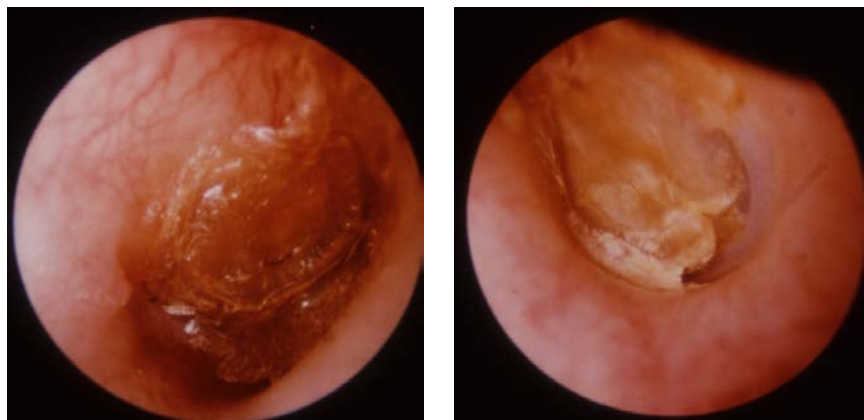

Middle Ear: Acute Otitis Media

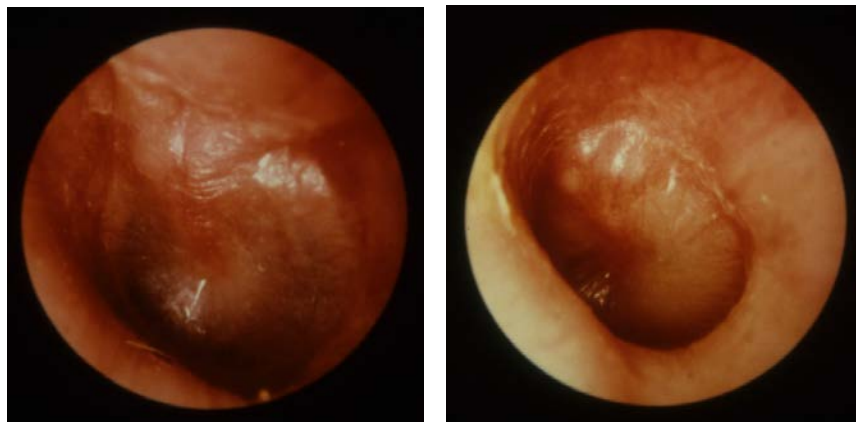

Early

Middle Ear: High Jugular Bulb



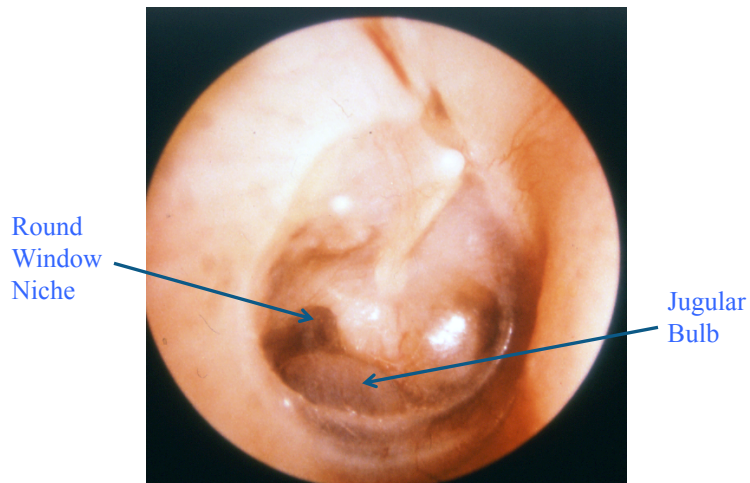

Middle Ear: Vascular Structures



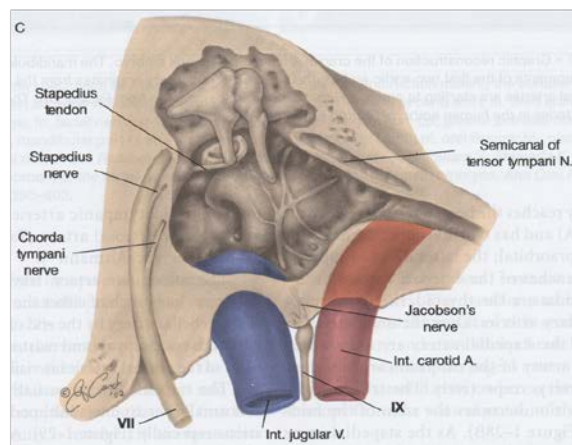

Middle Ear: Aberrant Carotid Artery



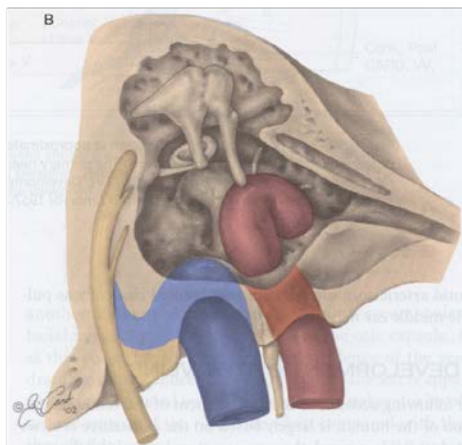

Middle Ear: Glomus Tympanicum



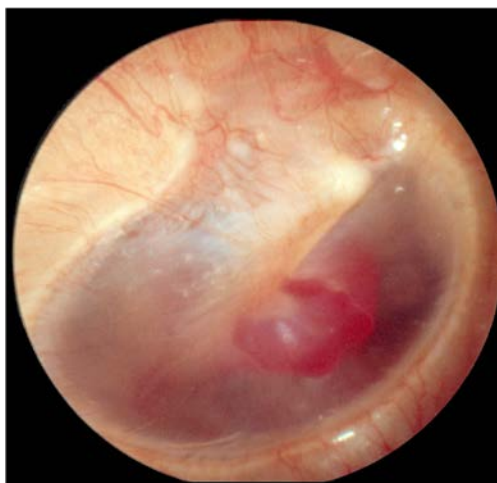

Glomus Jugulare



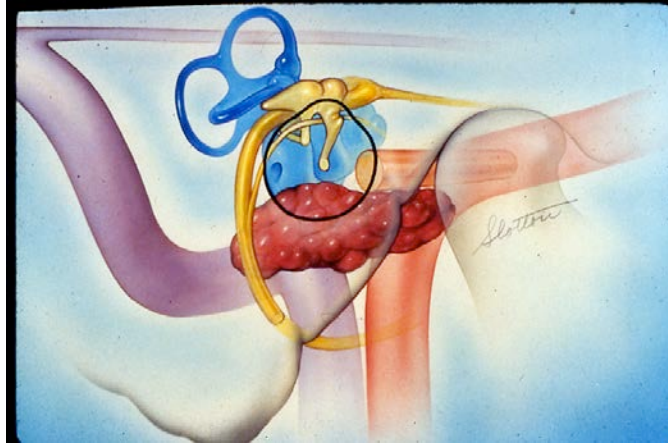

Glomus Jugulare





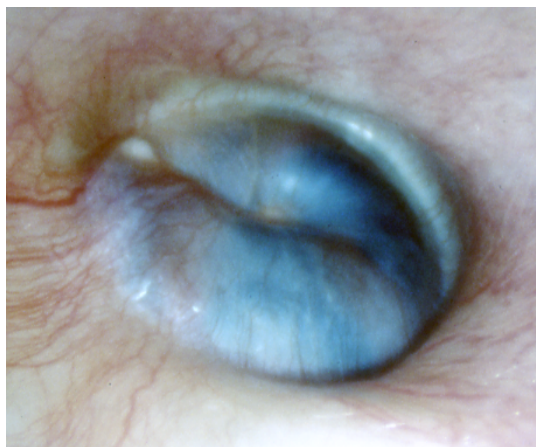

THANK YOU!

Questions:

Robert Battista

(630) 789-3110

r-battista2@northwestern.edu

continuedTM